RAD/ED ASIA
REPORT WITH CONFIDENCE

MRI Foot & Toes Mini-Fellowship
A Guided Online course

Report with Confidence

What's The Mini Fellowship About?

A Guided 30 day course where we cover the Imaging on MRI of intra and extra articular pathologies of the Foot & Toes. By the end of the Mini Fellowship you should be much more Confident to Assess and Report MRI of the Foot & Toes

What Do We Cover?

All the relevant Anatomy, Pathology, Clinical and Imaging findings. Where to Look, What to Look For and How to Report them more Confidently.

How Do You Learn It?

Daily posts with a combination of text, images, videos, dicoms, quizzes and the ability to ask questions to Dr Ravi throughout the course to guide you and clear doubts.

Who's Teaching

Dr Ravi, is the Director of Radiology Education Asia and a Senior Consultant Radiologist from Australia now in Singapore. He has been teaching MSK and Spine MRI for over 10 years and his aim in the courses is not just accumulating facts, but for you to be reporting more confidently at work.

His method of teaching is to simplify, without losing the essential things we need to know. For you to easily recognise the important anatomy, the relevant macroscopic pathology which helps to understand the imaging findings and for you to know where to look and what to look for. All of these help you to report a scan with Confidence and issue reports that you are proud of and will be respected by referrers.

Report with Confidence

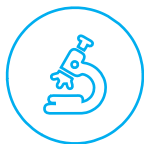

Guided Learning	Anatomy	Pathology	Knowledge

Dicoms	Videos	Ask	

Quiz	Badges	Certificate CME	

RAD/ED ASIA
RADIOLOGY EDUCATION ASIA

REPORT MORE CONFIDENTLY: TOPICS COVERED

1. **SEQUENCES/ REPORTING STRUCTURE/ APPROACH TO ASSESSING A SCAN**

2. **COALITION**
   - What is it, what's the normal anatomy I need to know
   - Xray, CT and MRI appearance of coalition
   - What to look for, how to assess and how to report

3. **CHOPART JOINT**
   - What's the bone & ligament Anatomy I need to know
   - Xray, CT and MRI appearance of chopart joint abnormalities
   - What to look for, how to assess and how to report

4. **SINUS TARSI**
   - What's the bone & ligament anatomy I need to know
   - MRI appearance of sinus tarsi abnormalities
   - What to look for, how to assess and how to report

5. **LIS FRANC**
   - What's the bone & ligament anatomy I need to know
   - Xray, CT and MRI appearance of lis franc abnormalities
   - What to look for, how to assess and how to report

6. **STRESS FRACTURES**
   - Xray, CT and MRI appearance of the common stress fractures
   - What to look for, how to assess and how to report

7. **TIBIAL TUNNEL**
   - What is it, what's the anatomy I need to know
   - MRI appearance of tibial tunnel lesions

   - What to look for, how to assess and how to report

8. **BAXTER'S NEUROPATHY**
   - What is it, what's the nerve anatomy i need to know
   - MRI appearance of neuropathy
   - What to look for, how to assess and how to report

9. **CHARCOTS ARTHROPATHY**
   - What is it, what's the anatomy I need to know
   - Xray, CT and MRI appearance of charcots
   - What to look for, how to assess and how to report

10. **MORTON'S NEUROMA & INTERMETATARSAL BURSA**
    - What is it, what's the anatomy I need to know
    - MRI appearance of morton's neuromas and intermetatarsal bursa
    - What to look for, how to assess and how to report

11. **PLANTAR PLATE**
    - What is it, what's the anatomy I need to know
    - MRI appearance of plantar plate abnormalities
    - What to look for, how to assess and how to report

12. **TURF TOE**
    - What is it, what's the anatomy I need to know
    - MRI appearance of plantar plate abnormalities
    - What to look for, how to assess and how to report

CPD FOR THE COURSE

30 CPD Hours for web-based learning by the Royal Australian and New Zealand College of Radiologists (RANZCR). RANZCR CPD/CME are recognised by most international licensing agencies. Please check with your licensing agency.

The Royal Australian and New Zealand College of Radiologists®

Scan QR Code or Visit http://bit.ly/learnfoottoesmri to register

f   https://www.facebook.com/RadEdAsia/

▶   https://www.youtube.com/c/radedasia

in   https://www.linkedin.com/in/radedasia/

🌐   https://radedasia.com/

📷   https://www.instagram.com/radedasia

📞   https://wa.me/6594882623

🐦   https://twitter.com/RadEdAsia

✈   https://t.me/radiologyedasia